

Patient Name	Ms. RAGINI	Client Name	Umkal Hospital	Specimen Received	16-Oct-2019
Age/Sex	32 Years/Female		Gurgaon	Specimen Type	Tissue
Patient ID	011910160009			Collection Date	16-Oct-2019 9
Specimen ID	MOLQ/B-1966/19			Report Date	18-Oct-2019

SURGICAL PATHOLOGY REPORT

Uterus with Cervix, Bilateral Tubes

DIAGNOSIS

CHRONIC CERVICITIS

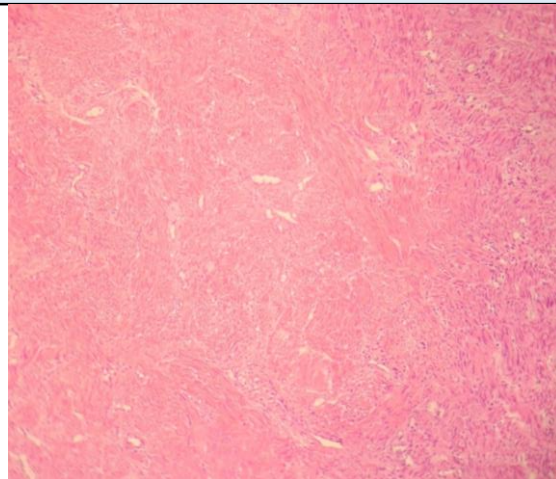

SPECIMEN

Uterus with Cervix,
Bilateral Tubes

GROSS

Container 1: Received 9x6 cm uterus with cervix.
 Container 2: (Labeled with Right Tube) Received 6x1.5 cm tube.
 Container 3: (Labeled with Left Tube) Received 10x1 cm tube.

Microscopy

Section examined shows

- 1) Endometrium with proliferative phase
- 2) Myometrium with muscle bundles
- 3) Cervix with mononuclear inflammatory cells
- 4) Right Tube is unremarkable and confirmed
- 5) Left Tube is unremarkable and confirmed

Note : All biopsy specimen will be stored for 15 (fifteen) days, block and slides for 5 (five) years only from the time of receipt at the laboratory. No request, for any of the above, will be entertained after the due date.

Reference

- i) Rosai and Ackerman's Surgical Pathology.
- ii) Modern Surgical Pathology.

A handwritten signature in black ink, appearing to read 'Gulshan', written over a light blue rectangular background.

Gulshan Yadav, MD
Consultant Pathologist