

Patient Name	Mrs. KRISHNA DEVI	Client Name	Vedic Hospital	Specimen Received	13-Oct-2019
Age/Sex	75YRS/F			Specimen Type	Tissue
Patient ID	011910130160			Collection Date	13-Oct-2019
Specimen ID	MOLQ/B-1956/19			Report Date	17-Oct-2019

SURGICAL PATHOLOGY REPORT

Potts spines

DIAGNOSIS

Granulomatous Reaction
(Tubercular pathology).

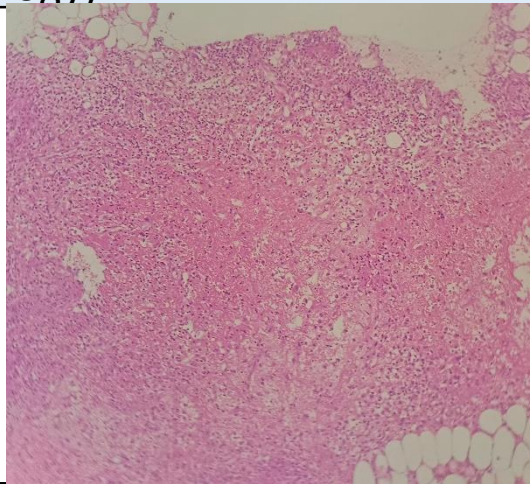

SPECIMEN

Potts spines

GROSS

Received multiple grayish white tissue piece.

Microscopy

Section examined shows epithelioid cells granuloma with histiocytes surrounded by lymphocytes necrosis and multinucleated giant cells.

Note : All biopsy specimen will be stored for 15 (fifteen)days, block and slides for 5(five) years only from the time of receipt at the laboratory. No request ,for any of the above ,will be entertained after the due date.

Reference

- i) Rosai and Ackerman's Surgical Pathology.
- ii) Modern Surgical Pathology.

Gulshan Yadav, MD
Consultant Pathologist