

Patient Name	Mr. BANWARI LAL	Client Name	Cygnus SuperSpeciality	Specimen Received	12-Oct-2019
Age/Sex	60/M	Hospital, Rewari		Specimen Type	Tissue
Patient ID	011910120373			Collection Date	12-Oct-2019
Specimen ID	MOLQ/B-1947/19			Report Date	16-Oct-2019

SURGICAL PATHOLOGY REPORT

Gynecomastia (side not mention).

DIAGNOSIS

Gynecomastia

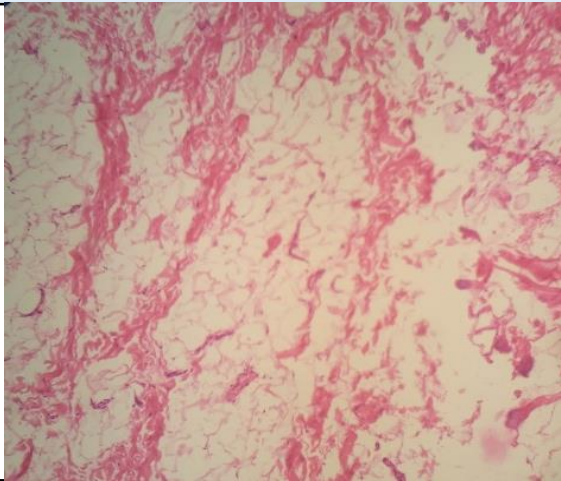

SPECIMEN

Gynecomastia (side not mention).

GROSS

Received multiple grayish white tissue piece, 7x5.5 cm in aggregate.

Microscopy

Section examined shows large number of ducts with cuboidal lining epithelium and round nucleus surrounded by stromal cells, blood vessels. Section also shows inflammatory cells seen.

No granuloma and no malignant cells seen.

Note : All biopsy specimen will be stored for 15 (fifteen)days, block and slides for 5(five) years only from the time of receipt at the laboratory. No request ,for any of the above ,will be entertained after the due date.

Reference

- i) Rosai and Ackerman's Surgical Pathology.
- ii) Modern Surgical Pathology.

Gulshan Yadav, MD
Consultant Pathologist