

Patient Name	Mr. KANHIYA	Client Name	Civil Hospital Sec-10	Specimen Received	12-Oct-2019
Age/Sex	15/m			Specimen Type	Tissue
Patient ID	011910120333			Collection Date	12-Oct-2019
Specimen ID	MOLQ/B-1947/19			Report Date	16-Oct-2019

SURGICAL PATHOLOGY REPORT

Left Gynecomastia

DIAGNOSIS

Gynecomastia

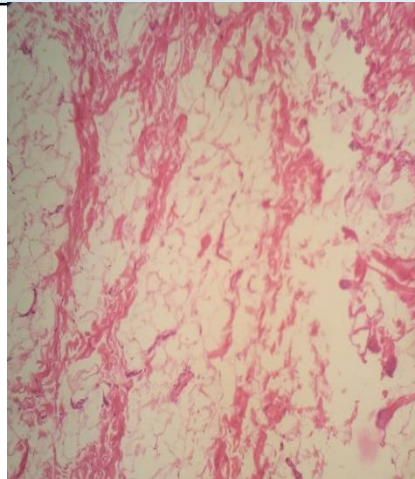

SPECIMEN

Left Gynecomastia

GROSS

Received 6.5x5.1 cm grayish white tissue piece.

Microscopy

Section examined shows large number of ducts with cuboidal lining epithelium and round nucleus surrounded by stromal cells, blood vessels. No granuloma and no malignant cells seen.

Note : All biopsy specimen will be stored for 15 (fifteen)days, block and slides for 5(five) years only from the time of receipt at the laboratory. No request ,for any of the above ,will be entertained after the due date.

Reference

- i) Rosai and Ackerman's Surgical Pathology.
- ii) Modern Surgical Pathology.

Gulshan Yadav, MD
Consultant Pathologist