

Patient Name	Mrs. MAYA	Client Name	Cygnus SuperSpeciality	Specimen Received	10/10/19
Age/Sex	42 YRS/F	Hospital, Rewari		Specimen Type	Tissue
Patient ID	011910100276			Collection Date	10/10/19
Specimen ID	MOLQ/B-1935/19			Report Date	15/10/19

SURGICAL PATHOLOGY REPORT

Infected sebaceous Cyst(Site not mentioned)

DIAGNOSIS

Infected Sebaceous Cyst

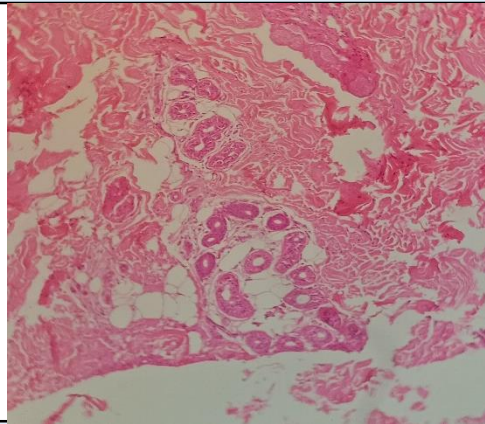

SPECIMEN

Infected sebaceous Cyst
(Site not mentioned)

GROSS

Received Autolyzed 2.4x2cm Greyish white tissue piece. Cut section shows Necrotic area.

Microscopy

Section examined shows Keratin Flakes ,Fibro collagenous tissue with large inflammatory cells (Lymphocyte ,Polymorphs, plasma cells)blood vessels. No granuloma seen and no malignant cells seen.

Note : All biopsy specimen will be stored for 15 (fifteen)days, block and slides for 5(five) years only from the time of receipt at the laboratory. No request ,for any of the above ,will be entertained after the due date.

Reference

- i) Rosai and Ackerman's Surgical Pathology.
- ii) Modern Surgical Pathology.


Gulshan Yadav, MD
Consultant Pathologist