

Patient Name	Mrs. PARMILA	Client Name	Pushpanjali Hospital	Specimen Received	05-10-19
Age/Sex	42 YRS/F	(Rewari)		Specimen Type	Tissue
Patient ID	011910050306			Collection Date	05-10-19
Specimen ID	MOLQ/B-1916/19			Report Date	09-10-2019

SURGICAL PATHOLOGY REPORT

Uterus with Cervix

DIAGNOSIS

Leiomyoma

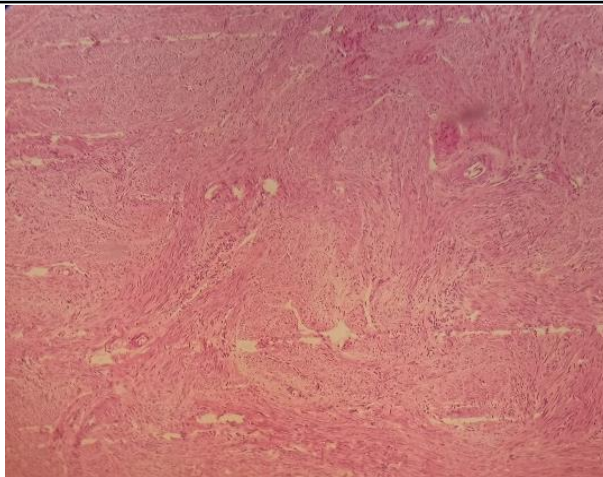

SPECIMEN

Uterus with Cervix

GROSS

Received 9.5x7 cm uterus with cervix with bilateral tubes. Cut section from the uterus shows 4.8x4.3cm fibroid and obliterating endometrial cavity.

Microscopy

Section examined shows

- 1) Fibroid with interlacing muscle bundles.
- 2) Cervix with mononuclear inflammatory cells
- 3) Bilateral tubes confirmed and unremarkable

Note : All biopsy specimen will be stored for 15 (fifteen) days, block and slides for 5 (five) years only from the time of receipt at the laboratory. No request, for any of the above, will be entertained after the due date.

Reference

- i) Rosai and Ackerman's Surgical Pathology.
- ii) Modern Surgical Pathology.

A handwritten signature in black ink, appearing to read 'Gulshan', written over a light blue rectangular background.

Gulshan Yadav, MD
Consultant Pathologist