

Patient Name	Ms. SHUGUFTA JAN/KUCHIPORA	Client Name	A-One Collection Centre, Jammu & Kashmir	Specimen Received	03/10/2019
Age/Sex	30 Years/Female			Specimen Type	Tissue
Patient ID	041910030016			Collection Date	03/10/2019
Specimen ID	MOLQ/B-1898/19			Report Date	07/10/2019

SURGICAL PATHOLOGY REPORT

Right Ovarian Cyst

DIAGNOSIS

SIMPLE CYST.

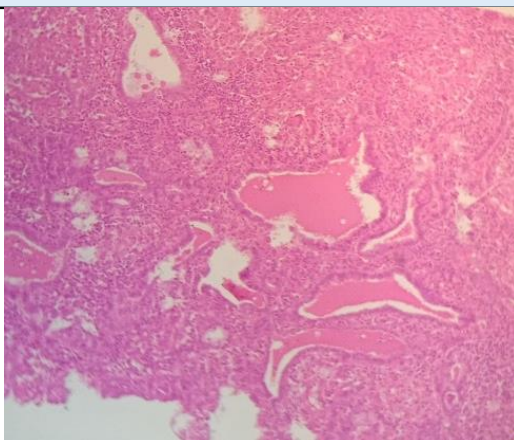

SPECIMEN

Right Ovarian Cyst

GROSS

Received 3.2x2cm grayish white tissue piece.

Microscopy

- Section examined shows cuboidal lining epithelium with small round nucleus with fibrocollagenous tissue. No granuloma and no malignant cells seen.

Note : All biopsy specimen will be stored for 15 (fifteen) days, block and slides for 5 (five) years only from the time of receipt at the laboratory. No request, for any of the above, will be entertained after the due date.

Reference

- Rosai and Ackerman's Surgical Pathology.
- Modern Surgical Pathology.

Gulshan Yadav, MD
Consultant Pathologist