

Patient Name	SHANU JAN W/O BILAL	Client Name	A-One Collection Centre, Jammu & Kashmir	Specimen Received	03/10/2019
	AH SHEIKH			Specimen Type	Tissue
Age/Sex	Years/Female			Collection Date	03/10/2019
Patient ID	041910030015			Report Date	07/10/2019
Specimen ID	MOLQ/B-1899/19				

SURGICAL PATHOLOGY REPORT

Myomectomy .

DIAGNOSIS

LEIOMYOMA.

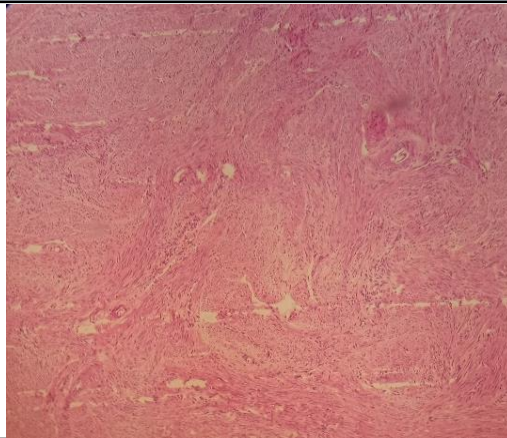

SPECIMEN

Myomectomy .

GROSS

Received 3.2x2cm grayish white tissue piece.

Microscopy

1. Section examined shows interlacing muscle bundles having oval nucleus. No granuloma and no malignant cells seen.

Note : All biopsy specimen will be stored for 15 (fifteen)days, block and slides for 5(five) years only from the time of receipt at the laboratory. No request ,for any of the above ,will be entertained after the due date.

Reference

- i) Rosai and Ackerman's Surgical Pathology.
- ii) Modern Surgical Pathology.

Gulshan Yadav, MD
Consultant Pathologist