Patient Name Client Name Kriti Hospital Mrs. SASHI Specimen Received 03/10/2019 Age/Sex 34 Years/Female Specimen Type Tissue Patient ID 011910030168 **Collection Date** 03/10/2019 Specimen ID MOLQ/B-1892/19 Report Date 07/10/2019

SURGICAL PATHOLOGY REPORT

Uterus with Cervix

DIAGNOSIS

CHRONIC CERVICITIS

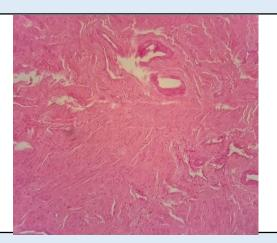

SPECIMEN

Uterus with Cervix

GROSS

Received 8.5x6 cm long uterus with cervix already cut open.

Microscopy

- 1. Section examined shows
 - 1)Endometrium with proliferative phase
 - 2) Myometrium with muscle bundles
 - 3)Cervix with mononuclear inflammatory cells

Note: All biopsy specimen will be stored for 15 (fifteen)days, block and slides for 5(five) years only from the time of receipt at the laboratory. No request ,for any of the above ,will be entertained after the due date.

Reference

- i) Rosai and Ackerman's Surgical Pathology.
- ii) Modern Surgical Pathology.

Gulshan Yadav, MD
Consultant Pathologist

Report generated at MolQ Laboratory, Gurgaon