

<b>Patient Name</b>	Mrs. PAYAL MISHRA	<b>Client Name</b>	Welcome Hospital Delhi	<b>Specimen Received</b>	01-10-19
<b>Age/Sex</b>	34 YRS/F			<b>Specimen Type</b>	Tissue
<b>Patient ID</b>	011910020128			<b>Collection Date</b>	01-10-19
<b>Specimen ID</b>	MOLQ/B-1890/19			<b>Report Date</b>	04-10-2019

## SURGICAL PATHOLOGY REPORT

Endometrium

### DIAGNOSIS

### Proliferative Phase

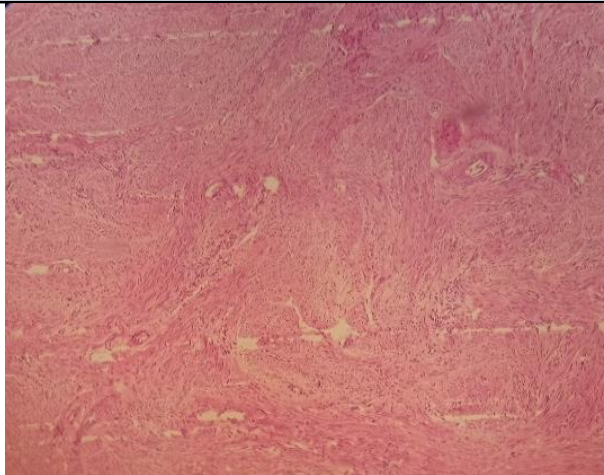

#### SPECIMEN

Endometrium

#### GROSS

Received multiple grayish white tissue piece.

#### Microscopy

Scanty cellularity section examined shows small and tortuous endometrial glands with columnar lining epithelium with round nucleus. Stroma shows mononuclear inflammatory cells. No granuloma and no malignant cells seen.

**Note :** All biopsy specimen will be stored for 15 (fifteen) days, block and slides for 5 (five) years only from the time of receipt at the laboratory. No request, for any of the above, will be entertained after the due date.

#### Reference

- i) Rosai and Ackerman's Surgical Pathology.
- ii) Modern Surgical Pathology.

**Gulshan Yadav, MD**  
Consultant Pathologist