

| | | | | | |
|---------------------|----------------|--------------------|-------------------------|--------------------------|----------|
| Patient Name | Ms. MONIKA | Client Name | Care Diagnostics Centre | Specimen Received | 02/10/19 |
| Age/Sex | 16 YRS/F | | | Specimen Type | Tissue |
| Patient ID | 011910020088 | | | Collection Date | 02/10/19 |
| Specimen ID | MOLQ/B-1889/19 | | | Report Date | 04/10/19 |

SURGICAL PATHOLOGY REPORT

Left Breast Lump

DIAGNOSIS

Benign Breast Lesion

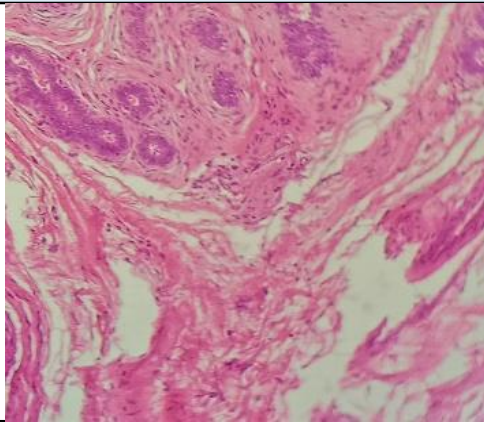

SPECIMEN

Left Breast Lump

GROSS

Received 3x3.2 cm grayish white tissue piece.

Microscopy

Section examined shows ducts with cuboidal epithelium with small round nucleus surrounded by fibro collagenous tissue.

No granuloma seen. No malignant cells seen.

Note : All biopsy specimen will be stored for 15 (fifteen)days, block and slides for 5(five) years only from the time of receipt at the laboratory. No request ,for any of the above ,will be entertained after the due date.

Reference

- i) Rosai and Ackerman's Surgical Pathology.
- ii) Modern Surgical Pathology.



Gulshan Yadav, MD
Consultant Pathologist