

<b>Patient Name</b>	Ms. SHOBHA SHARMA	<b>Client Name</b>	Lifeaid Wellness Centre	<b>Specimen Received</b>	02-10-19
<b>Age/Sex</b>	40 YRS/F	(Rewari)		<b>Specimen Type</b>	Tissue
<b>Patient ID</b>	011910020059			<b>Collection Date</b>	02-10-19
<b>Specimen ID</b>	MOLQ/B-1887/19(2)			<b>Report Date</b>	05-10-2019

## SURGICAL PATHOLOGY REPORT

Endometrial curetting

### DIAGNOSIS

**Disordered Proliferative Phase**

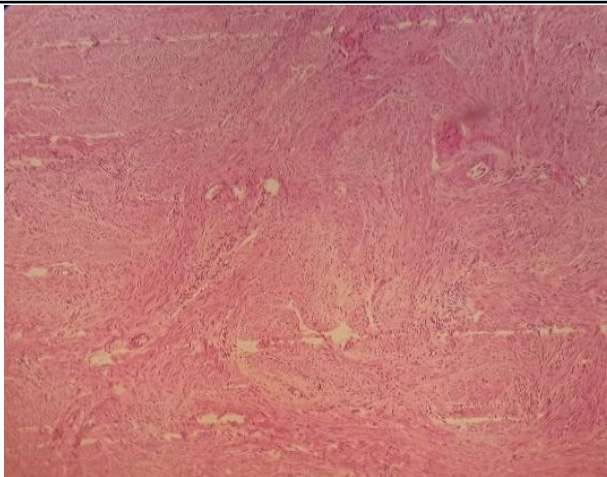

#### **SPECIMEN**

Endometrial curetting

#### **GROSS**

Received multiple grayish white tissue piece

#### **Microscopy**

Section examined shows small and tortuous endometrial glands with cuboidal to columnar lining epithelium with round nucleus. Stroma shows mononuclear inflammatory cells and fibrin. No granuloma and no malignant cells seen.

**Note :** All biopsy specimen will be stored for 15 (fifteen)days, block and slides for 5(five) years only from the time of receipt at the laboratory. No request ,for any of the above ,will be entertained after the due date.

#### **Reference**

- i) Rosai and Ackerman's Surgical Pathology.
- ii) Modern Surgical Pathology.

A handwritten signature in black ink, appearing to read 'Gulshan', written over a light blue rectangular background.

**Gulshan Yadav, MD**  
**Consultant Pathologist**