

Patient Name	NUSRAT MANZOOR WANDAKPORA	Client Name	A-One Collection Centre, Jammu & Kashmir	Specimen Received	30-09-2019
Age/Sex	36 YRS/F			Specimen Type	Tissue
Patient ID	041909300007			Collection Date	30-09-2019
Specimen ID	MOLQ/B-1876/19			Report Date	03-10-2019

SURGICAL PATHOLOGY REPORT

(RPOC)/Missed abortion

DIAGNOSIS

Retained Product Of Conception

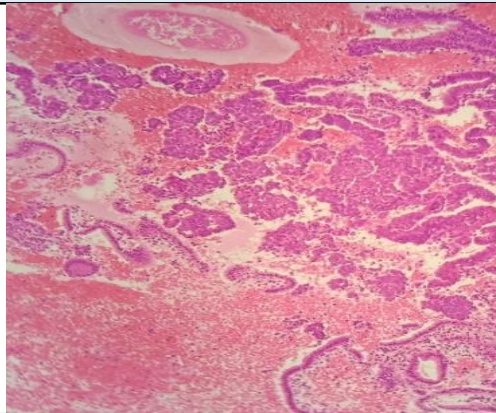

SPECIMEN

(RPOC)/Missed abortion

GROSS

Received multiple grayish white tissue piece.(Two container received)

Microscopy

Section examined shows endometrial glands.
Stroma shows mononuclear decidual cells with trophoblastic cells seen.
No granuloma and no malignant cells seen.

Note : All biopsy specimen will be stored for 15 (fifteen)days, block and slides for 5(five) years only from the time of receipt at the laboratory. No request ,for any of the above ,will be entertained after the due date.

Reference

- i) Rosai and Ackerman's Surgical Pathology.
- ii) Modern Surgical Pathology.

Gulshan Yadav, MD
Consultant Pathologist