

Patient Name	Mr. RIZWAN	Client Name	Galaxy Care Diagnostics,	Specimen Received	29-Sep-19
Age/Sex	26 Years/male		Palwal	Specimen Type	Tissue
Patient ID	011909290213			Collection Date	29-Sep-19
Specimen ID	MOLQ/B-1873/19			Report Date	01-Oct-19

SURGICAL PATHOLOGY REPORT

Appendix

DIAGNOSIS

ACUTE APPENDICITIS

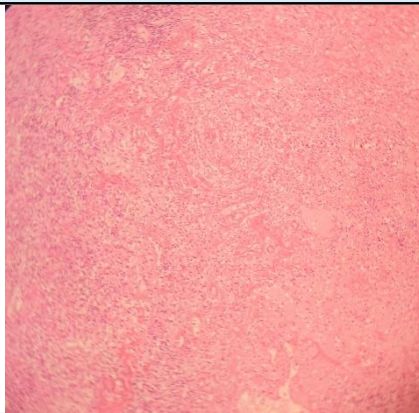

SPECIMEN

Appendix

GROSS

Received 6.7X2.1 cm long appendix. Cut section shows feco-lith.

Microscopy

1. Section examined shows lymphoid follicles with ulcerative mucosa. Deeper tissue shows inflammatory cells (polymorphs and lymphocytes).
2. No granuloma seen. No malignant cells seen.

Note : All biopsy specimen will be stored for 15 (fifteen)days, block and slides for 5(five) years only from the time of receipt at the laboratory. No request ,for any of the above ,will be entertained after the due date.

Reference

- i) Rosai and Ackerman's Surgical Pathology.
- ii) Modern Surgical Pathology.

Gulshan Yadav, MD
Consultant Pathologist