

Patient Name	Mrs. NIRMALA	Client	Path Star Diagnostic	Specimen Received	28/09/19
Age/Sex	49 Years/Female			Specimen Type	Tissue
Patient ID	011909280195			Collection Date	28/09/19
Specimen ID	MOLQ/B-1867/19			Report Date	01/10/19

SURGICAL PATHOLOGY REPORT Uterus with Cervix

DIAGNOSIS

Leiomyoma

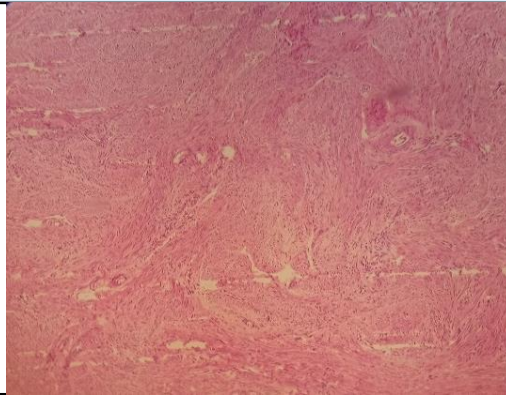

SPECIMEN

Uterus with Cervix

GROSS

Received 10x5.9 cm uterus with cervix with bilateral adnexa. Ovary size 2.2x2.5 cm, 2.3x2.5cm.

Microscopy

Section examined shows

- 1) Endometrium with proliferative phase
- 2) Myometrium with muscle bundles
- 3) Cervix with mononuclear inflammatory cells
- 4) Fibroid with interlacing muscle bundles.
- 5) Ovary with luteal and tube unremarkable with Paratubal cyst.
- 6) Other Ovary with luteal and tube unremarkable with Paratubal cyst

Note : All biopsy specimen will be stored for 15 (fifteen) days, block and slides for 5 (five) years only from the time of receipt at the laboratory. No request, for any of the above, will be entertained after the due date.

Reference

- i) Rosai and Ackerman's Surgical Pathology.
- ii) Modern Surgical Pathology.

A handwritten signature in black ink, appearing to read 'Gulshan', written over a light blue rectangular background.

Gulshan Yadav, MD
Consultant Pathologist