

Patient Name	Mrs. PINKI	Client Name	Vedic Hospital	Specimen Received	21-Sep-19
Age/Sex	30 YRS/F			Specimen Type	Tissue
Patient ID	011909250204			Collection Date	21-Sep-19
Specimen ID	MOLQ/B-1853/19			Report Date	28-Sep-2019

SURGICAL PATHOLOGY REPORT

Left side axillary lump

DIAGNOSIS

Accessory Breast tissue.

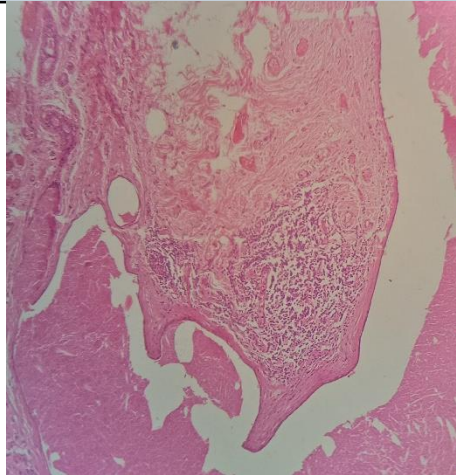

SPECIMEN

Left side axillary lump

GROSS

Received multiple yellowish tissue piece measuring 9.8x7.5cm in aggregate.

Microscopy

Section examined shows fibro collagenous tissue mature adipose cells and ducts. NO granuloma and no malignant cells seen.

Note : All biopsy specimen will be stored for 15 (fifteen)days, block and slides for 5(five) years only from the time of receipt at the laboratory. No request ,for any of the above ,will be entertained after the due date.

Reference

- i) Rosai and Ackerman's Surgical Pathology.
- ii) Modern Surgical Pathology.

Gulshan Yadav, MD
Consultant Pathologist