

<b>Patient Name</b>	Mr. SANJEET	<b>Client Name</b>	Umkal Hospital	<b>Specimen Received</b>	21-Sep-19
<b>Age/Sex</b>	21 YRS/M			<b>Specimen Type</b>	Tissue
<b>Patient ID</b>	011909210368			<b>Collection Date</b>	21-Sep-19
<b>Specimen ID</b>	MOLQ/B-1828/19			<b>Report Date</b>	30-Sep-2019

## SURGICAL PATHOLOGY REPORT

Piles

### DIAGNOSIS

**Hemorrhoid**

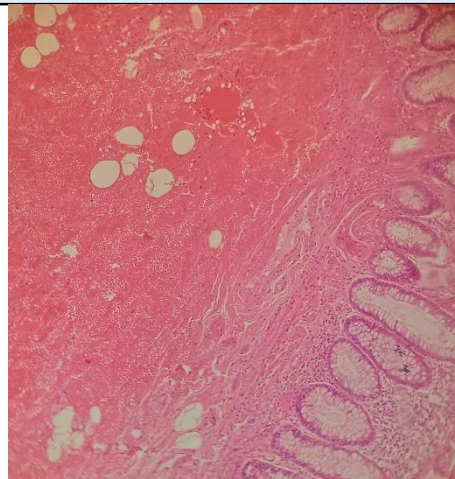

#### SPECIMEN

Piles

#### GROSS

Received 5.9x1.9cm grayish white tissue piece.

#### Microscopy

Section examined shows submucosal glands, mucosal lining epithelium, fibro collagenous tissue and inflammatory cells, blood vessels, mature adipose cells. No granuloma and no malignant cells seen.

**Note :** All biopsy specimen will be stored for 15 (fifteen)days, block and slides for 5(five) years only from the time of receipt at the laboratory. No request ,for any of the above ,will be entertained after the due date.

#### Reference

- i) Rosai and Ackerman's Surgical Pathology.
- ii) Modern Surgical Pathology.

**Gulshan Yadav, MD**  
Consultant Pathologist