

Patient Name	Mrs. POOJA	Client Name	Lifeaid Wellness Centre	Specimen Received	24-Sep-19
Age/Sex	21 Years/Female			Specimen Type	Tissue
Patient ID	011909240344			Collection Date	24-Sep-19
Specimen ID	MOLQ/B-1851/19			Report Date	28-Sep-2019

SURGICAL PATHOLOGY REPORT

Right tube with gestational sac.

DIAGNOSIS

Ectopic Pregnancy

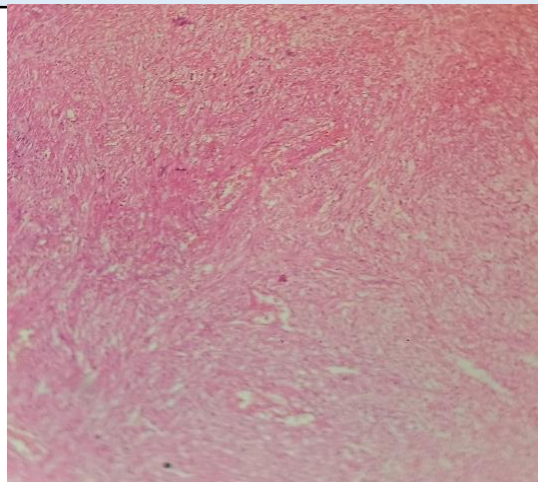

SPECIMEN

Right tube with gestational sac.

GROSS

Received 10x3cm grayish white tissue piece

Microscopy

Section examined shows blood clot and trophoblastic cells No villi seen.
No granuloma and no malignant cells seen.

Note : All biopsy specimen will be stored for 15 (fifteen)days, block and slides for 5(five) years only from the time of receipt at the laboratory. No request ,for any of the above ,will be entertained after the due date.

Reference

- i) Rosai and Ackerman's Surgical Pathology.
- ii) Modern Surgical Pathology.

Gulshan Yadav, MD
Consultant Pathologist