Patient Name Age/Sex **Patient ID**

Specimen ID

Mrs. TASLEEMA/WUYAN

27 Years/Female 041909230023 MOLQ/B-1833/19

Client Name A-One Collection Centre, Jammu & Kashmir Specimen Received Specimen Type **Collection Date**

Report Date

23-Sep-2019 Tissue 23-Sep-2019 27-Sep-2019

SURGICAL PATHOLOGY REPORT

Retained Product of Conception

DIAGNOSIS

Retained Product of Conception

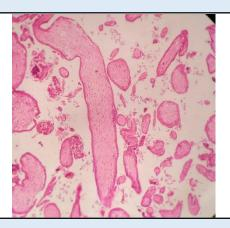

SPECIMEN

Retained Product of Conception

GROSS

Received autolyzed multiple grayish white tissue piece 4x4.5 cm in aggregate.

Microscopy

- 1. Section examined shows autolyzed tissue with loss of cellular details.
- 2. Section also shows trophoblastic cells and decidual cells.
- No granuloma and no malignant cells.

Note: All biopsy specimen will be stored for 15 (fifteen)days, block and slides for 5(five) years only from the time of receipt at the laboratory. No request ,for any of the above ,will be entertained after the due date.

Reference

- i) Rosai and Ackerman's Surgical Pathology.
- ii) Modern Surgical Pathology.

Gulshan Yadav, MD **Consultant Pathologist**

Report generated at MolQ Laboratory, Gurgaon