

Patient Name	Mrs. CHANDANI THAKRAN	Client	Lifeaid Wellness Centre	Specimen Received	21-Sep-2019
Age/Sex	29 YRS/F			Specimen Type	Tissue
Patient ID	011909210384			Collection Date	21-Sep-2019
Specimen ID	MOLQ/B-1829/19			Report Date	27-Sep-2019

SURGICAL PATHOLOGY REPORT

Large soft tissue of right axilla.

DIAGNOSIS

Accessory Breast Tissue



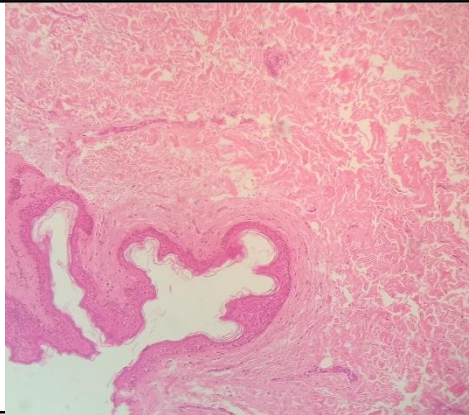

SPECIMEN

Large soft tissue of right axilla.

GROSS

Received autolyzed 7x7cm,4.4x3.3cm yellowish tissue piece with skin attached.

Microscopy

Section examined shows large number of duct with cuboidal lining with round nucleus surrounded by fibro collagenous tissue, blood vessels and few inflammatory cells. No granuloma and no malignant cells seen.

Note : All biopsy specimen will be stored for 15 (fifteen)days, block and slides for 5(five) years only from the time of receipt at the laboratory. No request ,for any of the above ,will be entertained after the due date.

Reference

- i) Rosai and Ackerman's Surgical Pathology.
- ii) Modern Surgical Pathology.

**Gulshan Yadav, MD
Consultant Pathologist**