

Patient Name	Mrs. Manjula	Client Name	Life Wellness Center	Specimen Received	21-Sep-2019
Age/Sex	53 Years/Female			Specimen Type	Tissue
Patient ID	011909210255			Collection Date	21-Sep-2019
Specimen ID	MOLQ/B-1823/19			Report Date	27-Sep-2019

SURGICAL PATHOLOGY REPORT

Endometrium

DIAGNOSIS

SIMPLE HYPERPLASIA WITHOUT ATYPIA

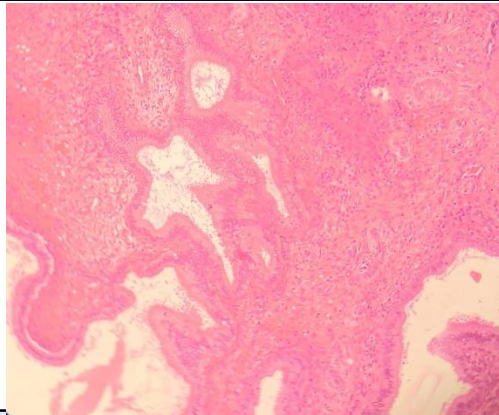

SPECIMEN

Endometrium

GROSS

Received multiple greyish white tissue piece.

Microscopy

1. Section examined shows small and cystically dilated endometrial glands with columnar lining with small round nucleus.
2. Stroma shows mononuclear inflammatory cells.
3. No granuloma seen. No malignant cells seen.

Note : All biopsy specimen will be stored for 15 (fifteen) days, block and slides for 5 (five) years only from the time of receipt at the laboratory. No request, for any of the above, will be entertained after the due date.

Reference

- i) Rosai and Ackerman's Surgical Pathology.
- ii) Modern Surgical Pathology.

**Gulshan Yadav, MD
Consultant Pathologist**