

Patient Name	Mrs. HEM LATA	Client Name	Home Collection	Specimen Received	21-Sep-19
Age/Sex	46 Years/Female			Specimen Type	Tissue
Patient ID	011909210078			Collection Date	21-Sep-19
Specimen ID	MoIQ-IHC-35092019			Report Date	26-Sep-19

SURGICAL PATHOLOGY REPORT

Liver Biospy (Metastasis-Adenocarcinoma)

DIAGNOSIS

Estrogen Receptor α - Positive
Progesterone Receptor- Negative
Her-2/neu- Negative

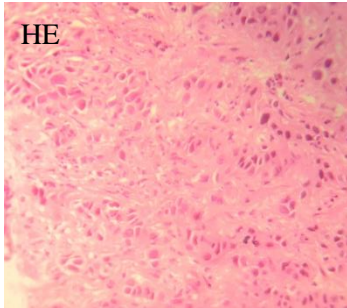

Fig. 1

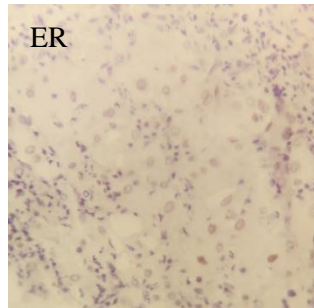

Fig. 2

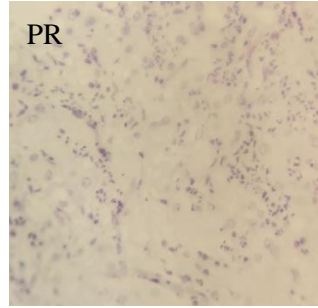

Fig. 3

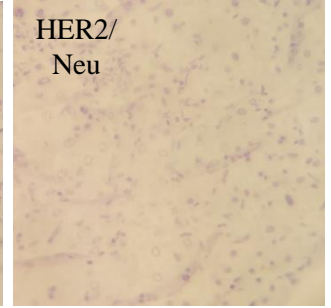

Fig. 4

SPECIMEN

Liver Biospy (Metastasis-Adenocarcinoma)

GROSS

Received one FFPE labeled with H/P/860/19

Microscopy

Estrogen Receptor α (ER)

-% Cells immunoreactive – 12%

Intensity- + (Score 1)

Internal control-Positive

Interpretation-Positive

Allred Score: 03/08

Progesterone Receptor (PR)

-% Cells immunoreactive – 00%

Intensity- Score 0

Internal control-Positive

Interpretation-Negative

Allred Score: 00/08

Her-2/neu

-% Cells immunoreactive – 00%

Intensity- Score 0

Internal control-Positive

Interpretation-Negative

Allred Score: 00/08

Note : All biopsy specimen will be stored for 15 (fifteen)days, block and slides for 5(five) years only from the time of receipt at the laboratory.

No request ,for any of the above ,will be entertained after the due date.

Reference

i) Rosai and Ackerman's Surgical Pathology.

ii) Modern Surgical Pathology.

Gulshan Yadav, MD
Consultant Pathologist