

Patient Name	Mr. MANAUWAR HUSSAIN	Client Name	Unique Lab, Tauru	Specimen Received	20-Sep-2019
Age/Sex	34 YRS/M			Specimen Type	Tissue
Patient ID	011909200240			Collection Date	20-Sep-2019
Specimen ID	MOLQ/B-1810/19			Report Date	25-Sep-2019

SURGICAL PATHOLOGY REPORT

Sebaceous Cyst ? (Right Neck)

DIAGNOSIS

Sebaceous Cyst.

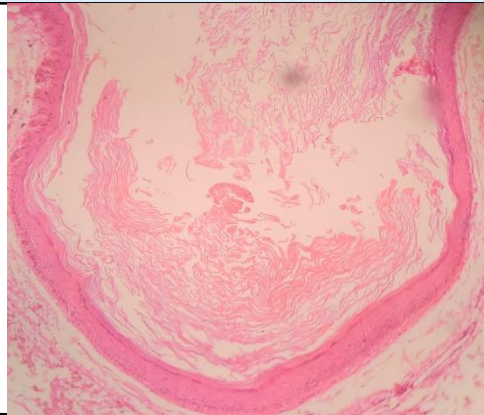

SPECIMEN

Sebaceous Cyst ? (Right Neck)

GROSS

Received 2x1 cm grayish white tissue piece.

Microscopy

Section examined shows squamous lining epithelium with keratin flakes. Deeper tissue shows fibrocollagenous tissue and blood vessels.

No granuloma and no malignant cells seen.

Note : All biopsy specimen will be stored for 15 (fifteen)days, block and slides for 5(five) years only from the time of receipt at the laboratory. No request ,for any of the above ,will be entertained after the due date.

Reference

- i) Rosai and Ackerman's Surgical Pathology.
- ii) Modern Surgical Pathology.

**Gulshan Yadav, MD
Consultant Pathologist**