

Patient Name	Mrs. SUNITA	Client Name	Expert Healthcare Centre	Specimen Received	19-Sep-2019
Age/Sex	35 Years/Female	Client Code		Specimen Type	Tissue
Patient ID	011909190170	Ref. Doctor		Collection Date	19-Sep-2019
Specimen ID	MOLQ/B-1796/19			Report Date	24-Sep-2019

SURGICAL PATHOLOGY REPORT

Uterus with Cervix

DIAGNOSIS

Leiomyoma

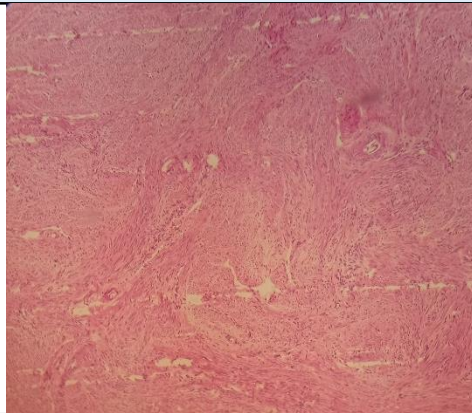

SPECIMEN

Uterus with Cervix

GROSS

Received 7x5cmcm uterus with cervix with bilateral adnexa cut section shows 1x1cm fibroid . Ovary size 2x3 cm, 5.6x2.1 cm cut section shows 1x1cm cyst and clear fluid.

Microscopy

Section examined shows

- 1)Endometrium with proliferative phase
- 2)Myometrium with muscle bundles
- 3)Cervix with mononuclear inflammatory cells
- 4)Fibroid with interlacing muscle bundles
- 4)Ovary with simple cyst and tube unremarkable
- 5)Other ovary with simple cyst and tube unremarkable

Note : All biopsy specimen will be stored for 15 (fifteen)days, block and slides for 5(five) years only from the time of receipt at the laboratory. No request ,for any of the above ,will be entertained after the due date.

Reference

- i) Rosai and Ackerman's Surgical Pathology.
- ii) Modern Surgical Pathology.

A handwritten signature in black ink, appearing to read 'Gulshan', written over a light blue rectangular background.

**Gulshan Yadav, MD
Consultant Pathologist**