

Patient Name	Mr. HEMANT CHAUHAN	Client Name	Lifeaid Wellness Centre	Specimen Received	14/09/19
Age/Sex	47 Years/Male			Specimen Type	Tissue
Patient ID	011909140137			Collection Date	14/09/19
Specimen ID	MOLQ/B-1772/19			Report Date	20/09/19

SURGICAL PATHOLOGY REPORT

Large Sebaceous cyst for Head.

DIAGNOSIS

Sebaceous Cyst (Head)

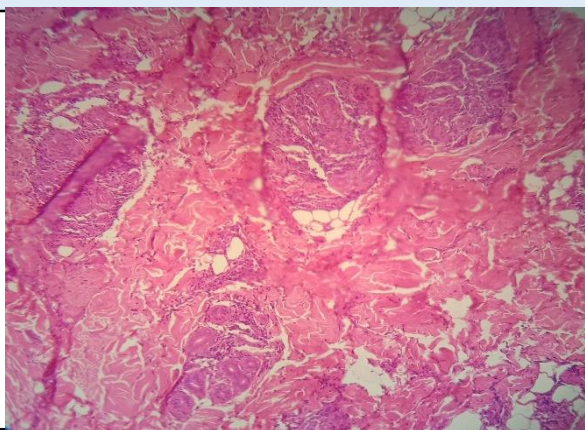

SPECIMEN

Large Sebaceous cyst for Head.

GROSS

Received two grayish white tissue piece measuring 2.6x2.3cm and 3.5x2.9cm Cut section shows necrotic material.

Microscopy

Section examined shows squamous lining epithelium with round nucleus with Parakeratosis, fibro collagenous tissue lymphocytes, plasma cells and polymorphs and mature adipose cells and hair follicle and glands with multinucleated giant cells and calcified tissue .

Note : All biopsy specimen will be stored for 15 (fifteen)days, block and slides for 5(five) years only from the time of receipt at the laboratory. No request ,for any of the above ,will be entertained after the due date.

Reference

- i) Rosai and Ackerman's Surgical Pathology.
- ii) Modern Surgical Pathology.

Gulshan Yadav, MD
Consultant Pathologist