

Patient Name	MEENA DEVI	Client Name	Lalita Memorial	Specimen Received	13-Sep-2019
Age/Sex	45 YRS/F		Hospital Pvt. Ltd. (Rewari)	Specimen Type	Tissue
Patient ID	011909130341			Collection Date	13-Sep-2019
Specimen ID	MOLQ/B-1757/19			Report Date	18-Sep-2019

SURGICAL PATHOLOGY REPORT

Uterus with Cervix

DIAGNOSIS

CHRONIC CERVICITIS

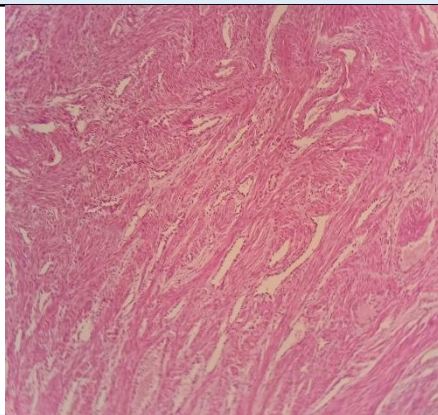

SPECIMEN

Uterus with Cervix

GROSS

Received 8.5x5.6 cm uterus with cervix with bilateral adnexa. Ovaries size measuring 2x3 cm and 3x4 cm (cut section shows blood clot).

Microscopy

Section examined shows

- 1) Endometrium with proliferative phase
- 2) Myometrium with adenomyosis
- 3) Cervix with endocervical glands, fibrocollagenous tissue, blood vessels and inflammatory cells
- 4) Ovary with Hemorrhagic Cyst and tube unremarkable
- 5) Other ovary with Luteal Cyst and tube unremarkable

Note : All biopsy specimen will be stored for 15 (fifteen) days, block and slides for 5 (five) years only from the time of receipt at the laboratory. No request, for any of the above, will be entertained after the due date.

Reference

- i) Rosai and Ackerman's Surgical Pathology.
- ii) Modern Surgical Pathology.

Gulshan Yadav, MD
Consultant Pathologist