

Patient Name	Mrs. ARTI	Client Name	Sanjeevani Path Lab,	Specimen Received	13-Sep-2019
Age/Sex	35 Years/Female		Najafgarh	Specimen Type	Tissue
Patient ID	011909130271			Collection Date	13-Sep-2019
Specimen ID	MOLQ/B-1753/19			Report Date	18-Sep-2019

SURGICAL PATHOLOGY REPORT

Uterine Fibroid

DIAGNOSIS

LEIOMYOMA

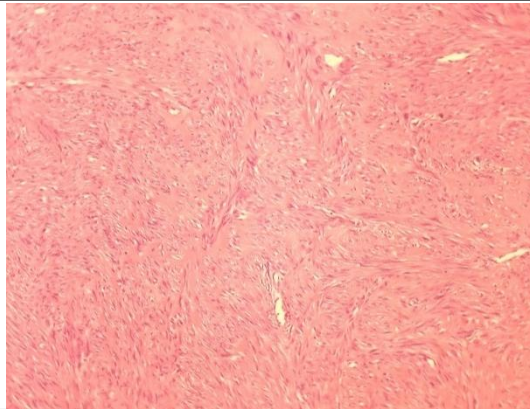

SPECIMEN

Uterine Fibroid

GROSS

Received 7x6 cm greyish white tissue piece.

Microscopy

Section examined shows interlacing muscle bundles.

No granuloma seen. No malignant cells seen.

Note : All biopsy specimen will be stored for 15 (fifteen)days, block and slides for 5(five) years only from the time of receipt at the laboratory. No request ,for any of the above ,will be entertained after the due date.

Reference

- i) Rosai and Ackerman's Surgical Pathology.
- ii) Modern Surgical Pathology.

**Gulshan Yadav, MD
Consultant Pathologist**