

Patient Name	Mrs. SUPYAR	Client Name	Chiranjivi Diagnostic	Specimen Received	13-Sep-2019
Age/Sex	32 Years/Female			Specimen Type	Tissue
Patient ID	011909130215	Jharsa		Collection Date	13-Sep-2019
Specimen ID	MOLQ/B-1750/19			Report Date	18-Sep-2019

SURGICAL PATHOLOGY REPORT

Ovarian Cyst (Left)

DIAGNOSIS

DERMOID CYST WITH HEMORRHAGIC CYST (LEFT OVARY)

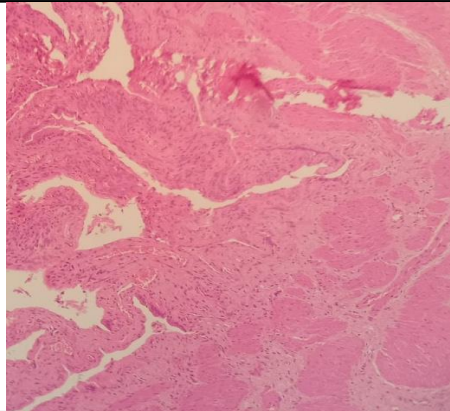

SPECIMEN

Ovarian Cyst (Left)

GROSS

Received 10.7x7.1 cm greyish white tissue piece. Cut section shows necrotic material and hair.

Microscopy

Section examined shows large number of RBCs, fibrocollagenous tissue. No granuloma seen. No malignant cells seen.

Note : All biopsy specimen will be stored for 15 (fifteen)days, block and slides for 5(five) years only from the time of receipt at the laboratory. No request ,for any of the above ,will be entertained after the due date.

Reference

- i) Rosai and Ackerman's Surgical Pathology.
- ii) Modern Surgical Pathology.

**Gulshan Yadav, MD
Consultant Pathologist**