

<b>Patient Name</b>	<b>Master. DIVIK</b>	<b>Client Name</b>	Chiranjivi Diagnostic	<b>Specimen Received</b>	13-Sep-2019
<b>Age/Sex</b>	6 Years/Male		Jharsa	<b>Specimen Type</b>	Tissue
<b>Patient ID</b>	011909130213			<b>Collection Date</b>	13-Sep-2019
<b>Specimen ID</b>	MOLQ/B-1749/19			<b>Report Date</b>	18-Sep-2019

## SURGICAL PATHOLOGY REPORT

Left Inguinal Hernial Repair

### DIAGNOSIS

**HERNIAL SAC CONFIRMED**



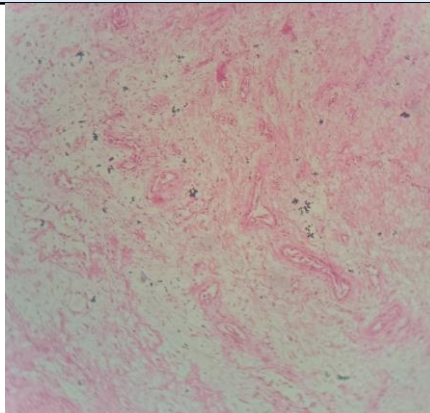

#### SPECIMEN

Left Inguinal Hernial Repair

#### GROSS

Received autolyzed 2.8x1.8 cm greyish white tissue piece.

#### Microscopy

Section examined shows tissue with autolytic changes with fibrocollagenous tissue and blood vessels. No granuloma seen. No malignant cells seen.

**Note :** All biopsy specimen will be stored for 15 (fifteen)days, block and slides for 5(five) years only from the time of receipt at the laboratory. No request ,for any of the above ,will be entertained after the due date.

#### Reference

- i) Rosai and Ackerman's Surgical Pathology.
- ii) Modern Surgical Pathology.

**Gulshan Yadav, MD**  
Consultant Pathologist