

<b>Patient Name</b>	Mrs. MITHLESH	<b>Client Name</b>	Civil Hospital Sec-10	<b>Specimen Received</b>	10-Sep-2019
<b>Age/Sex</b>	40 Years/Female	<b>Client Code</b>		<b>Specimen Type</b>	Tissue
<b>Patient ID</b>	011909100375	<b>Ref. Doctor</b>		<b>Collection Date</b>	10-Sep-2019
<b>Specimen ID</b>	MOLQ/B-1730/19			<b>Report Date</b>	17-Sep-2019

## SURGICAL PATHOLOGY REPORT

Uterus with Cervix

### DIAGNOSIS

**LEIOMYOMA**

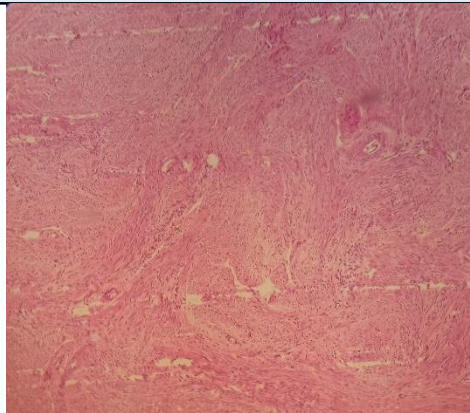

#### SPECIMEN

Uterus with Cervix

#### GROSS

Received 9.8 x7.9 cm uterus with cervix. Cut section shows 5x5.2cm fibroid.

#### Microscopy

1. Section examined shows
2. 1)Endometrium with proliferative phase
3. 2)Myometrium with superficial adenomyosis
4. 3)Cervix with mononuclear inflammatory cells
5. 4)Fibroid with interlacing muscle bundles.

**Note :** All biopsy specimen will be stored for 15 (fifteen)days, block and slides for 5(five) years only from the time of receipt at the laboratory. No request ,for any of the above ,will be entertained after the due date.

#### Reference

- i) Rosai and Ackerman's Surgical Pathology.
- ii) Modern Surgical Pathology.

**Gulshan Yadav, MD**  
Consultant Pathologist