

Patient Name	SHER MOHD	Client Name	Aggarwal Path Lab, NUH	Specimen Received	07/03/2019
Age/Sex	... Years/Male			Specimen Type	Tissue
Patient ID	011908240272			Collection Date	07/03/2019
Specimen ID	MOLQ/B-1622/19			Report Date	11/03/2019

SURGICAL PATHOLOGY REPORT

(Right and left)? thigh

Benign Mesenchymal Lesion.

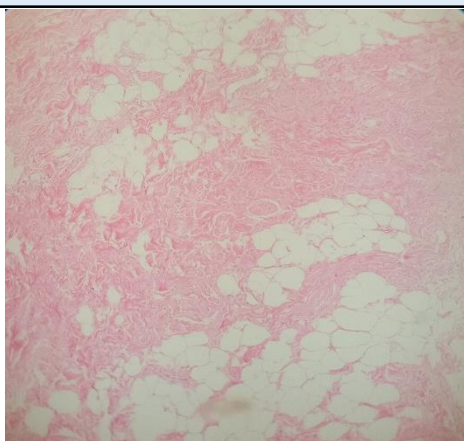

SPECIMEN

(Right and left)? thigh

GROSS

Received yellowish tissue pieces measuring 3.2x1.8cm in aggregate.

Microscopy

1. Section examined shows mature adipose cells, fibro collagenous tissue, blood vessels and few inflammatory cells.
2. No granuloma and no malignant cells seen.

Note : All biopsy specimen will be stored for 15 (fifteen) days, block and slides for 5 (five) years only from the time of receipt at the laboratory. No request for any of the above, will be entertained after the due date.

Reference

- i) Rosai and Ackerman's Surgical Pathology.
- ii) Modern Surgical Pathology.



Gulshan Yadav, MD
Consultant Pathologist