

<b>Patient Name</b>	SHER MOHD	<b>Client Name</b>	Aggarwal Path Lab, NUH	<b>Specimen Received</b>	07/09/2019
<b>Age/Sex</b>	... Years/Male			<b>Specimen Type</b>	Tissue
<b>Patient ID</b>	011908240272			<b>Collection Date</b>	07/09/2019
<b>Specimen ID</b>	MOLQ/B-1622/19			<b>Report Date</b>	13/09/2019

## SURGICAL PATHOLOGY REPORT

(Right and left)? thigh

### Benign Mesenchymal Lesion.

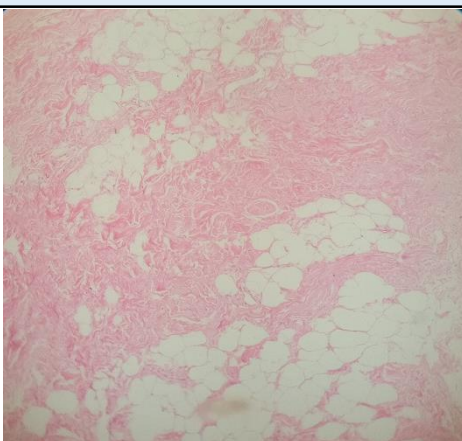

#### **SPECIMEN**

(Right and left)? thigh

#### **GROSS**

Received yellowish tissue pieces measuring 3.2x1.8cm in aggregate.

#### **Microscopy**

1. Section examined shows mature adipose cells, fibro collagenous tissue, blood vessels and few inflammatory cells.
2. No granuloma and no malignant cells seen.

**Note :** All biopsy specimen will be stored for 15 (fifteen) days, block and slides for 5 (five) years only from the time of receipt at the laboratory. No request for any of the above, will be entertained after the due date.

#### **Reference**

- i) Rosai and Ackerman's Surgical Pathology.
- ii) Modern Surgical Pathology.

**Gulshan Yadav, MD**  
Consultant Pathologist