

<b>Patient Name</b>	<b>Mrs. CHANDERKALA</b>	<b>Client Name</b>	Lalita Memorial Hospital	<b>Specimen Received</b>	07-09-2019
<b>Age/Sex</b>	52 Years/Female		Pvt. Ltd. (Rewari)	<b>Specimen Type</b>	Tissue
<b>Patient ID</b>	011909070312			<b>Collection Date</b>	07-09-2019
<b>Specimen ID</b>	MOLQ/B-1722/19			<b>Report Date</b>	12 09 2019

## SURGICAL PATHOLOGY REPORT

### Cervical polyp

#### DIAGNOSIS

**Chronic Cervicitis.**

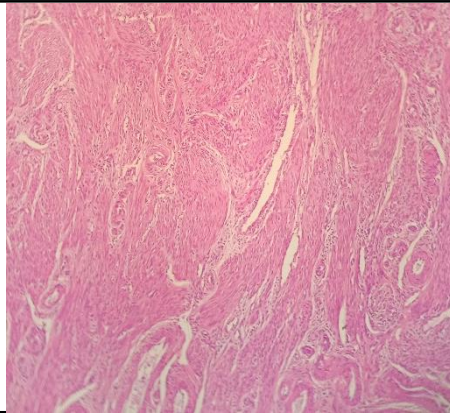

#### **SPECIMEN**

Cervical polyp

#### **GROSS**

Received multiple grayish white tissue piece, 1.3x1.1 cm in aggregate.

#### **Microscopy**

Section examined shows squamous lining epithelium with round nucleus with endocervical glands and inflammatory cells.

No granuloma and no malignant cells.

**Note :** All biopsy specimen will be stored for 15 (fifteen)days, block and slides for 5(five) years only from the time of receipt at the laboratory. No request ,for any of the above ,will be entertained after the due date.

#### **Reference**

- i) Rosai and Ackerman's Surgical Pathology.
- ii) Modern Surgical Pathology.

**Gulshan Yadav, MD**  
Consultant Pathologist