

Patient Name	Mr. NIRMAL	Client Name	Chauhan Hospital	Specimen Received	06-09-2019
Age/Sex	52 Years/Male			Specimen Type	Tissue
Patient ID	011909060197			Collection Date	06-09-2019
Specimen ID	MOLQ/B-1711/19			Report Date	12 09 2019

SURGICAL PATHOLOGY REPORT

Appendix with mesenteric tissue

DIAGNOSIS

ACUTE APPENDICITIS

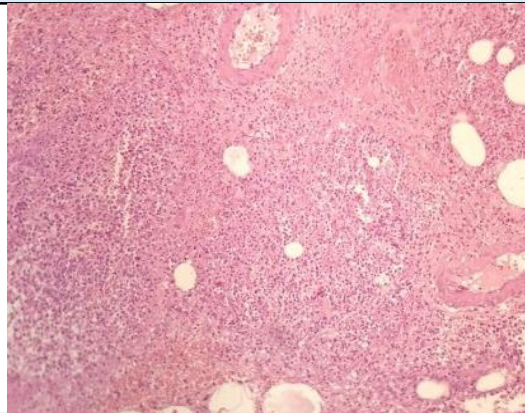

SPECIMEN

Appendix with mesenteric tissue

GROSS

Received 4.7x0.7cm long appendix with multiple greyish white tissue piece.

Microscopy

Section examined shows lymphoid follicles with ulcerative mucosa. Deeper tissue shows inflammatory cells (polymorphs and lymphocytes) and mesenteric tissue shows adipose cells. No granuloma seen. No malignant cells seen.

Note : All biopsy specimen will be stored for 15 (fifteen) days, block and slides for 5 (five) years only from the time of receipt at the laboratory. No request ,for any of the above ,will be entertained after the due date.

Reference

- i) Rosai and Ackerman's Surgical Pathology.
- ii) Modern Surgical Pathology.

Gulshan Yadav, MD
Consultant Pathologist