

<b>Patient Name</b>	<b>Mrs. PAVITA</b>	<b>Client Name</b>	Path Star Diagnostic	<b>Specimen Received</b>	07/09/19
<b>Age/Sex</b>	45 Years/Female			<b>Specimen Type</b>	Tissue
<b>Patient ID</b>	011909070181			<b>Collection Date</b>	07/09/19
<b>Specimen ID</b>	MOLQ/B-1717/19			<b>Report Date</b>	11/09/19

## SURGICAL PATHOLOGY REPORT

### Endometrium

#### DIAGNOSIS

#### PROLIFERATIVE PHASE

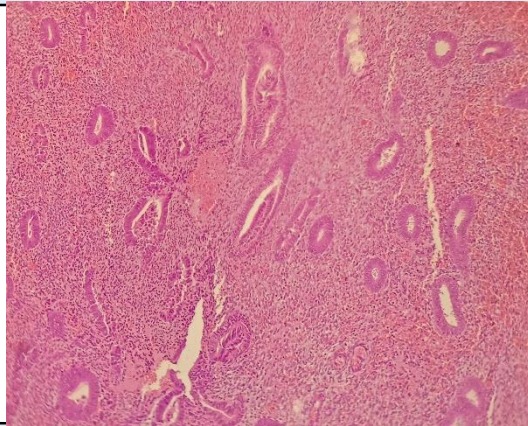

#### **SPECIMEN**

Endometrium

#### **GROSS**

Received multiple grayish white tissue piece.

#### **Microscopy**

Section examined shows small and tortuous endometrial glands with columnar lining epithelium. Stroma shows mononuclear inflammatory cells, blood clot and fibrin. No granuloma seen. No malignant cells seen.

**Note :** All biopsy specimen will be stored for 15 (fifteen)days, block and slides for 5(five) years only from the time of receipt at the laboratory. No request ,for any of the above ,will be entertained after the due date.

#### **Reference**

- i) Rosai and Ackerman's Surgical Pathology.
- ii) Modern Surgical Pathology.

**Gulshan Yadav, MD**  
Consultant Pathologist