

Patient Name	Mrs. KRISHNA DEVI	Client Name	Expert Healthcare Centre	Specimen Received	06/09/19
Age/Sex	39 Years/Female			Specimen Type	Tissue
Patient ID	011909060118			Collection Date	06/09/19
Specimen ID	MOLQ/B-1710/19			Report Date	10/09/19

SURGICAL PATHOLOGY REPORT

Gall Bladder

DIAGNOSIS

CHOLECYSTITIS

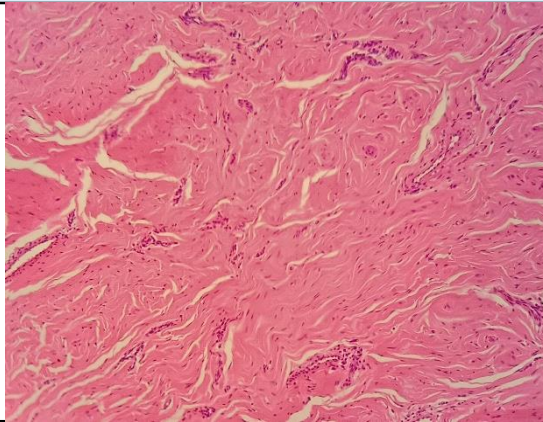

SPECIMEN

Gall Bladder

GROSS

Received 6.9x3.1cm long gall bladder already cut open no stones.

Microscopy

Section examined shows ulcerative mucosa and Rokitansky-Aschoff sinuses (irregularly shaped tubular structures lined by cuboidal lining epithelium with round to oval nucleus) with fibrocollagenous tissue and inflammatory cells (lymphocytes).

Note : All biopsy specimen will be stored for 15 (fifteen) days, block and slides for 5 (five) years only from the time of receipt at the laboratory. No request, for any of the above, will be entertained after the due date.

Reference

- i) Rosai and Ackerman's Surgical Pathology.
- ii) Modern Surgical Pathology.

Gulshan Yadav, MD
Consultant Pathologist