

Patient Name	Ms. NEHA 38103	Client Name	Pushpanjali Hospital (Rewari)	Specimen Received	05/09/19
Age/Sex	22 Years/Female			Specimen Type	Tissue
Patient ID	011909050342			Collection Date	05/09/19
Specimen ID	MOLQ/B-1706/19			Report Date	10/09/19

SURGICAL PATHOLOGY REPORT

Bilateral tubes.

DIAGNOSIS

Bilateral tubes confirmed and unremarkable.

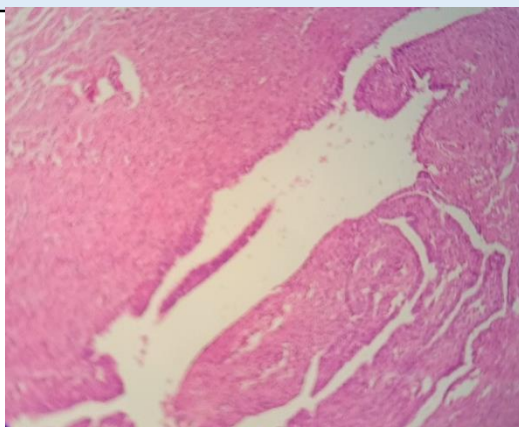

SPECIMEN

Bilateral tubes.

GROSS

Received two grayish white tissue piece measuring 1x0.5cm in same container.

Microscopy

Section examined shows bilateral tubes confirmed and unremarkable.

Note : All biopsy specimen will be stored for 15 (fifteen) days, block and slides for 5 (five) years only from the time of receipt at the laboratory. No request, for any of the above, will be entertained after the due date.

Reference

- Rosai and Ackerman's Surgical Pathology.
- Modern Surgical Pathology.



Gulshan Yadav, MD
Consultant Pathologist