

Patient Name	Mrs. SUSHMA	Client Name	Sanjeevani path Lab Naj	Specimen Received	04/09/19
Age/Sex	46 Years/Female			Specimen Type	Tissue
Patient ID	011909040150			Collection Date	04/09/19
Specimen ID	MOLQ/B-1701/19			Report Date	11/09/19

SURGICAL PATHOLOGY REPORT

Uterus with Cervix

DIAGNOSIS

Leiomyoma.

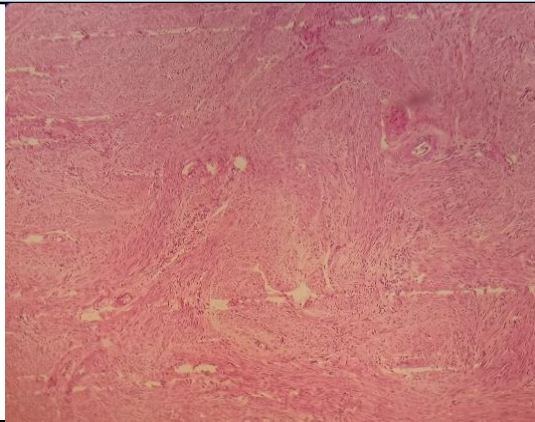

SPECIMEN

Uterus with Cervix

GROSS

Received 10x7 cm uterus with cervix already cut open with 4.2x4.5cm another tissue piece.

Microscopy

Section examined shows

- 1) Endometrium with proliferative phase
- 2) Myometrium with muscle bundles
- 3) Cervix with mononuclear inflammatory cells
- 4) Another tissue piece shows interlacing muscle bundles.

Note : All biopsy specimen will be stored for 15 (fifteen) days, block and slides for 5 (five) years only from the time of receipt at the laboratory. No request, for any of the above, will be entertained after the due date.

Reference

- i) Rosai and Ackerman's Surgical Pathology.
- ii) Modern Surgical Pathology.

Gulshan Yadav, MD
Consultant Pathologist