Patient Name Age/Sex Patient ID Specimen ID Mrs. MEENA 32 Years/Female 011909040101 MOLQ/B-1700/19 Client Name Chiranjeev Path Lab

Specimen Received Specimen Type Collection Date Report Date 04/09/19 Tissue 04/09/19 11/09/19

SURGICAL PATHOLOGY REPORT

Uterus with Cervix

DIAGNOSIS

Chronic Cervicitis with endometrial polyp.

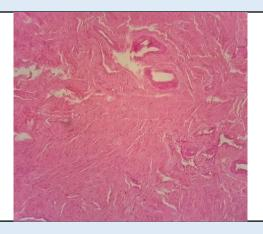

SPECIMEN

Uterus with Cervix

GROSS

Received 9x5.8 cm uterus with cervix with cut section shows 1x2cm endometrial polyp.

Microscopy

Section examined shows

- 1)Endometrium with proliferative phase
- 2) Myometrium with muscle bundles
- 3)Cervix with mononuclear inflammatory cells
- 4)Polyp shows endometrial glands with cuboidal lining epithelium with stromal cells.

Note: All biopsy specimen will be stored for 15 (fifteen)days, block and slides for 5(five) years only from the time of receipt at the laboratory. No request ,for any of the above ,will be entertained after the due date.

Reference

- i) Rosai and Ackerman's Surgical Pathology.
- ii) Modern Surgical Pathology.

Gulshan Yadav, MD Consultant Pathologist

Report generated at MolQ Laboratory, Gurgaon