

Patient Name	Mrs. RESHAM DEVI	Client Name	Path Star Diagnostic	Specimen Received	03/09/19
Age/Sex	59 Years/Female			Specimen Type	Tissue
Patient ID	011909030203			Collection Date	03/09/19
Specimen ID	MOLQ/B-1695/19			Report Date	09/09/19

SURGICAL PATHOLOGY REPORT

Endometrial biopsy

DIAGNOSIS

Kindly Co-relate Clinically and radiologically.

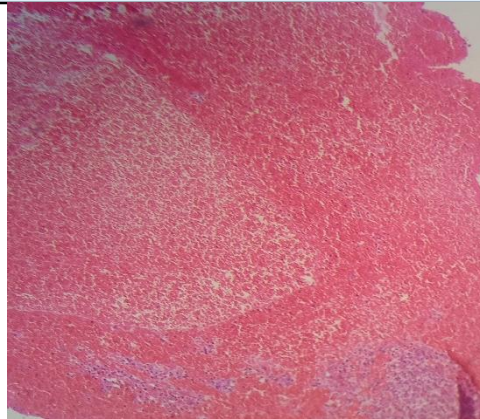

SPECIMEN

Endometrial biopsy

GROSS

Received multiple grayish white tissue piece.

Microscopy

Section examined shows Blood clot, inflammatory cells polymorphs, lymphocytes plasma cells, fibrin and squamous epithelial cells. No granuloma and no malignant cells seen.

Note : All biopsy specimen will be stored for 15 (fifteen)days, block and slides for 5(five) years only from the time of receipt at the laboratory. No request ,for any of the above ,will be entertained after the due date.

Reference

- i) Rosai and Ackerman's Surgical Pathology.
- ii) Modern Surgical Pathology.

**Gulshan Yadav, MD
Consultant Pathologist**