

<b>Patient Name</b>	Mr. AMAN SHARMA	<b>Client Name</b>	Umkal Hospital	<b>Specimen Received</b>	01/09/19
<b>Age/Sex</b>	28 Years/Male			<b>Specimen Type</b>	Tissue
<b>Patient ID</b>	011909010006			<b>Collection Date</b>	01/09/19
<b>Specimen ID</b>	MOLQ/B-1681/19			<b>Report Date</b>	07/09/19

## SURGICAL PATHOLOGY REPORT

### Rectal polyp

#### DIAGNOSIS

#### SKIN TAG

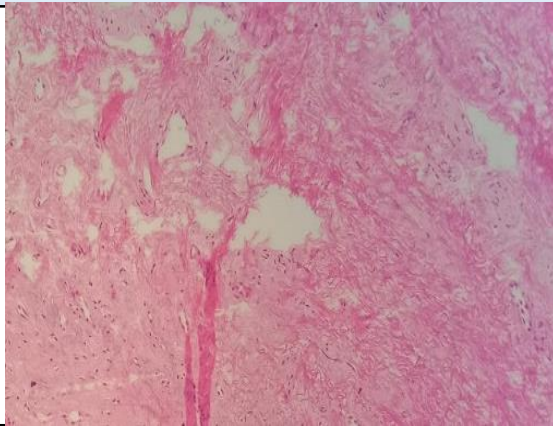

#### **SPECIMEN**

Rectal polyp

#### **GROSS**

Received 1.5x1 cm grayish white tissue piece.

#### **Microscopy**

Section examined shows squamous lining epithelium with round nucleus blood vessels, fibro collagenous tissue and inflammatory cells( lymphocytes, plasma cells).

No granuloma and no malignant cells seen.

**Note :** All biopsy specimen will be stored for 15 (fifteen)days, block and slides for 5(five) years only from the time of receipt at the laboratory. No request ,for any of the above ,will be entertained after the due date.

#### **Reference**

- i) Rosai and Ackerman's Surgical Pathology.
- ii) Modern Surgical Pathology.

**Gulshan Yadav, MD**  
Consultant Pathologist