

Patient Name	Miss. SHASHI	Client Name	Civil Hospital Sec-10	Specimen Received	31/08/19
Age/Sex	45 Years/Female			Specimen Type	Tissue
Patient ID	011908310348			Collection Date	31/08/19
Specimen ID	MOLQ/B-1678/19			Report Date	06/09/19

SURGICAL PATHOLOGY REPORT

Uterus with Multiple Fibroids.

DIAGNOSIS

CHRONIC CERVICITIS



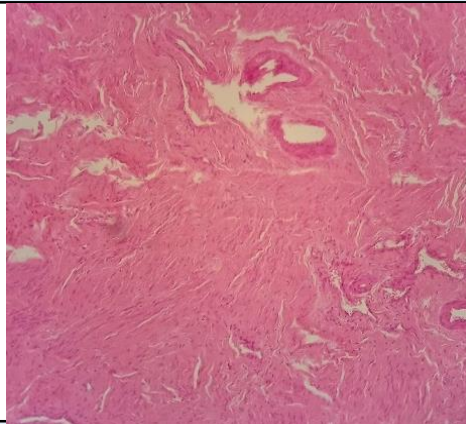

SPECIMEN

Uterus with Multiple Fibroids.

GROSS

Received 8.1x7.6 cm uterus with cervix. On further evaluation of the sample, no fibroids noticed.

Microscopy

Section examined shows

- 1) Endometrium with proliferative phase
- 2) Myometrium with muscle bundles
- 3) Cervix with mononuclear inflammatory cells

Note : All biopsy specimen will be stored for 15 (fifteen) days, block and slides for 5 (five) years only from the time of receipt at the laboratory. No request, for any of the above, will be entertained after the due date.

Reference

- i) Rosai and Ackerman's Surgical Pathology.
- ii) Modern Surgical Pathology.



Gulshan Yadav, MD
Consultant Pathologist