

Patient Name	Mrs. SARITA	Client Name	Shri Balaji Multispeciality	Specimen Received	30/08/19
Age/Sex	30 Years/Female		Hospital-Gurgaon	Specimen Type	Tissue
Patient ID	011908300032			Collection Date	30/08/19
Specimen ID	MOLQ/B-1667/19			Report Date	04/09/19

SURGICAL PATHOLOGY REPORT

Sebaceous cyst

DIAGNOSIS

Sebaceous cyst.

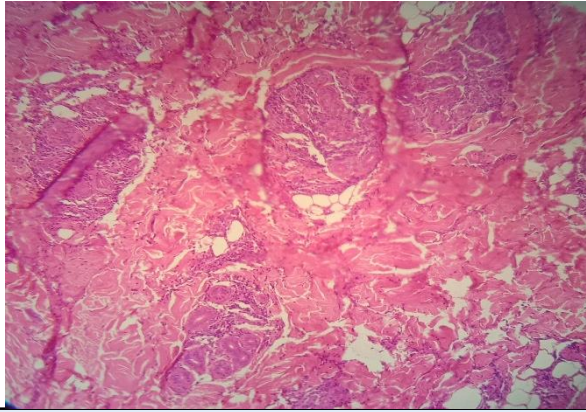

SPECIMEN

Sebaceous cyst

GROSS

Received 1x1.5cm grayish white tissue piece with skin cut section shows necrotic area.

Microscopy

Section examined shows squamous lining epithelium keratin flakes fibro collagenous tissue. No granuloma and no malignant cells seen.

Note : All biopsy specimen will be stored for 15 (fifteen)days, block and slides for 5(five) years only from the time of receipt at the laboratory. No request ,for any of the above ,will be entertained after the due date.

Reference

- i) Rosai and Ackerman's Surgical Pathology.
- ii) Modern Surgical Pathology.



Gulshan Yadav, MD
Consultant Pathologist