

<b>Patient Name</b>	Master. SAGAR	<b>Client Name</b>	Civil Hospital Sec-10	<b>Specimen Received</b>	29/08/19
<b>Age/Sex</b>	08 Years/Male			<b>Specimen Type</b>	Tissue
<b>Patient ID</b>	011908290255			<b>Collection Date</b>	29/08/19
<b>Specimen ID</b>	MOLQ/B-1652/19			<b>Report Date</b>	02/09/19

## SURGICAL PATHOLOGY REPORT

### Growth on lip

#### DIAGNOSIS

Kindly Co-relate with clinical finding.



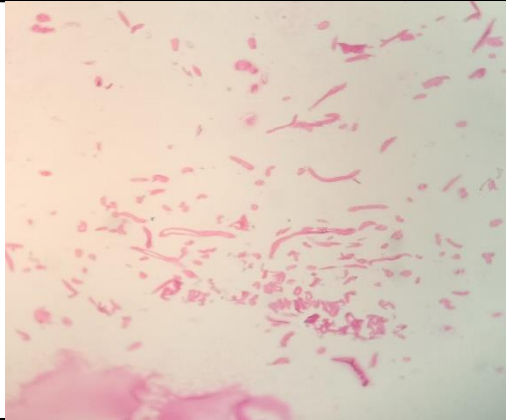

#### SPECIMEN

Growth on lip

#### GROSS

Received very tiny tissue piece.

#### Microscopy

Section examined shows very tiny tissue bits with keratin flakes only and few squamous cells round nucleus.

**Note :** All biopsy specimen will be stored for 15 (fifteen) days, block and slides for 5 (five) years only from the time of receipt at the laboratory. No request, for any of the above, will be entertained after the due date.

#### Reference

- i) Rosai and Ackerman's Surgical Pathology.
- ii) Modern Surgical Pathology.

A handwritten signature in black ink, appearing to read 'Gulshan'.

**Gulshan Yadav, MD**  
Consultant Pathologist