

Patient Name	Mrs. SHANTI	Client Name	Civil Hospital Sec-10	Specimen Received	29/08/19
Age/Sex	39 Years/Female			Specimen Type	Tissue
Patient ID	011908290220			Collection Date	29/08/19
Specimen ID	MOLQ/B-1657/19			Report Date	04/09/19

SURGICAL PATHOLOGY REPORT

Swelling left labia minora

DIAGNOSIS

Lipoma

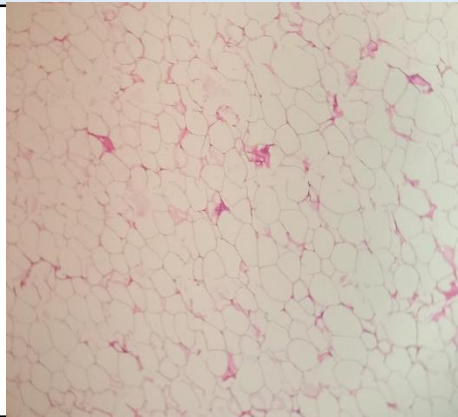

SPECIMEN

Swelling left labia minora

GROSS

Received 3.2x2.1cm yellowish tissue piece.

Microscopy

Section examined shows mature adipose cells. No granuloma and no malignant cells seen.

Note : All biopsy specimen will be stored for 15 (fifteen)days, block and slides for 5(five) years only from the time of receipt at the laboratory. No request ,for any of the above ,will be entertained after the due date.

Reference

- i) Rosai and Ackerman's Surgical Pathology.
- ii) Modern Surgical Pathology.

A handwritten signature in black ink, appearing to read 'Gulshan'.

Gulshan Yadav, MD
Consultant Pathologist