

Patient Name	Mrs. KRISHNA	Client Name	Walk-in	Specimen Received	29-Aug-2019
Age/Sex	47 Years/Female			Specimen Type	Tissue
Patient ID	011908290187			Collection Date	29-Aug-2019
Specimen ID	MOLQ/B-1661/19			Report Date	04-Sep-2019

SURGICAL PATHOLOGY REPORT

Uterus with Cervix

DIAGNOSIS

Leiomyoma.

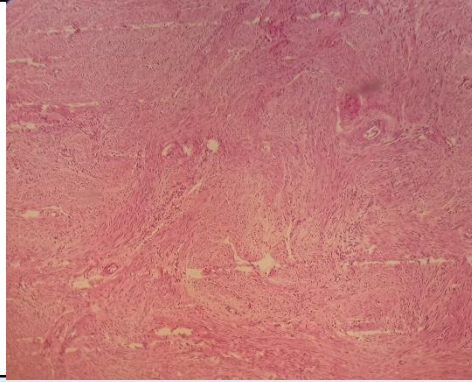

SPECIMEN

Uterus with Cervix

GROSS

Received 7.9x4 cm uterus with cervix prolapsed and other tissue piece measuring 3x2cm.

Microscopy

Section examined shows

- 1)Endometrium with proliferative phase
- 2)Myometrium with muscle bundles
- 3)Cervix with mononuclear inflammatory cells
- 4)Fibroid with Interlacing muscle bundles.

Note : All biopsy specimen will be stored for 15 (fifteen)days, block and slides for 5(five) years only from the time of receipt at the laboratory. No request ,for any of the above ,will be entertained after the due date.

Reference

- i) Rosai and Ackerman's Surgical Pathology.
- ii) Modern Surgical Pathology.


Guisnan Raav, MD
Consultant Pathologist