

<b>Patient Name</b>	<b>Mrs. SORAN LATA</b>	<b>Client Name</b>	Sai Nath Pathology Lab &	<b>Specimen Received</b>	29-Aug-2019
<b>Age/Sex</b>	55 Years/Female		X-Ray	<b>Specimen Type</b>	Tissue
<b>Patient ID</b>	011908290161	<b>Client Code</b>	MOLQ1189P	<b>Collection Date</b>	29-Aug-2019
<b>Specimen ID</b>	MOLQ/B-1654/19	<b>Ref. Doctor</b>		<b>Report Date</b>	04-Sep-2019

## SURGICAL PATHOLOGY REPORT

Ulcer right foot

### DIAGNOSIS

**Hyperkeratotic lesion with Hyperplastic lining epithelium.**  
**IHC for any mitotic activity(CK)**



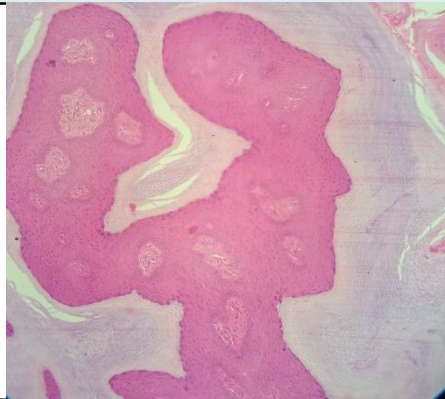

#### SPECIMEN

Ulcer right foot

#### GROSS

Received multiple grayish white tissue piece.

#### Microscopy

Section examined shows hyperkeratosis and parakeratosis, hyperkeratotic squamous lining epithelium and round nucleus with large number of blood vessels, fibro collagenous tissue.

**Note :** All biopsy specimen will be stored for 15 (fifteen)days, block and slides for 5(five) years only from the time of receipt at the laboratory. No request ,for any of the above ,will be entertained after the due date.

#### Reference

- i) Rosai and Ackerman's Surgical Pathology.
- ii) Modern Surgical Pathology.

**Gulshan Yadav, MD**  
**Consultant Pathologist**