

Patient Name	Mr. RAJESH KUMAR	Client Name	Lifeaid Wellness Centre	Specimen Received	27-08-2019
Age/Sex	39 Years/Male			Specimen Type	Tissue
Patient ID	011908270444			Collection Date	27-08-2019
Specimen ID	MOLQ/B-1641/19			Report Date	04-08-2019

SURGICAL PATHOLOGY REPORT

Anal tissue with haemorrhoids.

DIAGNOSIS

Haemorrhoids

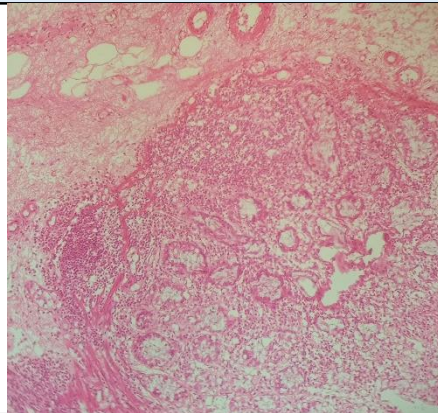

SPECIMEN

Anal tissue with haemorrhoids.

GROSS

Received 5.9x3.8cm grayish white tissue piece.

Microscopy

Section examined shows submucosal glands with lining epithelium. Deeper tissue shows large number of blood vessels. no granuloma and no malignant cells seen.

Note : All biopsy specimen will be stored for 15 (fifteen)days, block and slides for 5(five) years only from the time of receipt at the laboratory. No request ,for any of the above ,will be entertained after the due date.

Reference

- i) Rosai and Ackerman's Surgical Pathology.
- ii) Modern Surgical Pathology.

Gulshan Yadav, MD
Consultant Pathologist