

Patient Name	Mr. PRAKASH SHARMA	Client Name	Nova Diagnostics	Specimen Received	26-Aug-2019
Age/Sex	17 Years/Male	(Rewari)		Specimen Type	Tissue
Patient ID	011908260295			Collection Date	26-Aug-2019
Specimen ID	MOLQ/B-1636/19			Report Date	04-Sep-2019

SURGICAL PATHOLOGY REPORT

Left Proximal femur

DIAGNOSIS

Benign bone lesion strongly suspicious of Osteochondroma

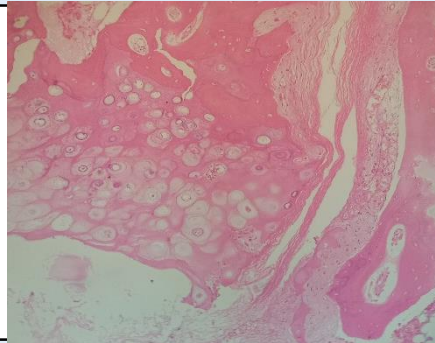

SPECIMEN

Left Proximal femur

GROSS

Received multiple grayish white tissue piece, 5x4 cm in aggregate.

Microscopy

Section examined shows bony trabeculae with marrow fats and marrow cells cartilage hyaline. No granuloma and no malignant cells seen.

Note : All biopsy specimen will be stored for 15 (fifteen)days, block and slides for 5(five) years only from the time of receipt at the laboratory. No request ,for any of the above ,will be entertained after the due date.

Reference

- i) Rosai and Ackerman's Surgical Pathology.
- ii) Modern Surgical Pathology.

**Gulshan Yadav, MD
Consultant Pathologist**