

Patient Name	Mr. SHYAM LAL	Client Name	Pushpanjali Hospital	Specimen Received	24-Aug-2019
Age/Sex	60 Years/Male	(Rewari)		Specimen Type	Tissue
Patient ID	011908240239			Collection Date	24-Aug-2019
Specimen ID	MOLQ/B-1620/19			Report Date	03-Sep-2019

SURGICAL PATHOLOGY REPORT

Cornea with vitreous

DIAGNOSIS

Endophthalmitis



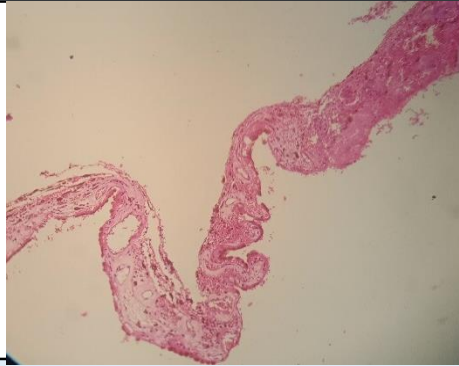

SPECIMEN

Cornea with vitreous

GROSS

Received multiple grayish white tissue piece, 2.3x2.2 cm in aggregate.

Microscopy

Section examined shows lining epithelium with melanin pigments, inflammatory cells composed (lymphocytes, polymorphs, plasma cells presence of Cyclitic membrane. No granuloma and no malignant cells seen.

Note : All biopsy specimen will be stored for 15 (fifteen) days, block and slides for 5 (five) years only from the time of receipt at the laboratory. No request, for any of the above, will be entertained after the due date.

Reference

- i) Rosai and Ackerman's Surgical Pathology.
- ii) Modern Surgical Pathology.

Gulshan Yadav, MD
Consultant Pathologist